Images in Clinical Tropical Medicine Furuncular Myiasis on Glans Penis

Marcelo Rosandiski Lyra,* Bruno Cruz Fonseca, and Nathasha Sbragio Ganem

Instituto de Pesquisa Clínica Evandro Chagas (IPEC), Fundação Oswaldo Cruz (Fiocruz), Rio de Janeiro, Brazil; Department of Infectious and Parasitary Diseases, Hospital Central do Exército (HCE), Rio de Janeiro, Brazil

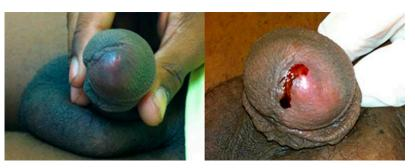

FIGURE 1. Nodule with central pore on the glans penis with serosanguinous discharge.

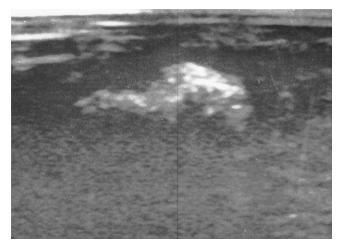

FIGURE 2. Ultrasound showed fusiform echogenic image.

A 20-year-old military soldier from Rio de Janeiro, Brazil presented a nodule with a central pore on the glans penis with serosanguineous discharge, bilateral inguinal lymphadenopathy, and severe local pain (Figure 1). He had returned from a military mission in a rural area with poor hygiene conditions 2 weeks earlier. Ultrasound assessment with color flow Doppler showed a fusiform irregular echogenic image measuring $11 \times 3 \times 6$ mm without urethra communication, confirming clinical suspicion of furuncular myiasis (Figure 2). He received ivermectin (200 µg/kg), and a *Dermatobia hominis* larva was surgically extracted (Figure 3).

Myiasis is an infestation of vertebrate hosts by larvae of flies that feed on living tissue, body fluids, or ingested foods. Furuncular myiasis is transmitted to vertebrate animals by a hematophagous insect, on whose abdomen a female botfly has deposited her eggs. When the blood-feeding vector encounters a warm-blooded animal, temperature change leads botfly eggs

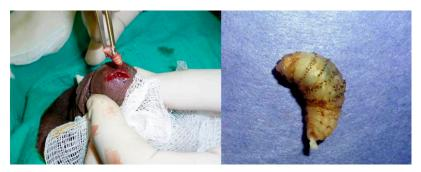

FIGURE 3. Surgical removal of *D. hominis* larva.

^{*}Address correspondence to Marcelo Rosandiski Lyra, Instituto de Pesquisa Clínica Evandro Chagas (IPEC), Fundação Oswaldo Cruz (Fiocruz), Av. Brasil 4365, Manguinhos, Rio de Janeiro, RJ, Brazil 21040-360. E-mail: marcelolyradermato@hotmail.com

to hatch.¹ Larvae enter the vertebrate host either through a hair follicle or the bite site or by directly burrowing in the skin, forming a nodular lesion. Penile myiasis is rare and can be confused with an STD, furunculosis, or glans abscess.²

Received November 28, 2013. Accepted for publication February 2, 2014.

Authors' addresses: Marcelo Rosandiski Lyra, Instituto de Pesquisa Clínica Evandro Chagas (IPEC), Fundação Oswaldo Cruz (Fiocruz), Rio de Janeiro, Brazil, E-mail: marcelolyradermato@hotmail.com. Bruno Cruz Fonseca and Natasha Sbragio Ganem, Department of Infectious and Parasitary Diseases, Hospital Central do Exército (HCE), Rio de Janeiro, Brazil, E-mails: bruno.cfonseca@hotmail.com. This is an open-access article distributed under the terms of the Creative Commons Attribution License, which permits unrestricted use, distribution, and reproduction in any medium, provided the original author and source are credited.

REFERENCES

- Maier H, Hönigsmann H, 2004. Furuncular myiasis caused by Dermatobia hominis, the human botfly. J Am Acad Dermatol 50: 26–30.
- Passos MRL, Ferreira DC, Arze WNC, Silva JCS, Passos FDL, Curvelo JAR, 2008. Penile myiasis as a differential diagnosis for genital ulcer: a case report. *Braz J Infect Dis 12:* 155–157.