



Peer Reviewed

Title:

Oral lichen sclerosus expressing extracellular matrix proteins and IgG4-positive plasma cells

Journal Issue:

[Dermatology Online Journal, 20\(9\)](#)

Author:

[de Aquino Xavier, Flavia Calo](#), Federal University of Bahia, Brazil
[Prates, Alisio Alves](#), Oswaldo Cruz Foundation, Salvador, Bahia, Brazil
[Gurgel, Clarissa Araujo](#), Federal University of Bahia, Brazil; Bom Jesus da Lapa, Bahia, Brazil
[de Souza, Tullio Geraldo](#), Aliança Hospital, Salvador, Bahia, Brazil
[Andrade, Rodrigo Guimaraes](#), Português Hospital, Salvador, Bahia, Brazil
[Goncalves Ramos, Eduardo Antonio](#), Oswaldo Cruz Foundation, Salvador, Bahia, Brazil
[Pedreira Ramalho, Luciana Maria](#), Federal University of Bahia, Brazil
[dos Santos, Jean Nunes](#), Federal University of Bahia, Brazil

Publication Date:

2014

Permalink:

<http://escholarship.org/uc/item/3q39n03w>

Author Bio:

Keywords:

lichen sclerosus et atrophicus, oral cavity, immunohistochemistry, metalloprotein, IgG4.

Local Identifier:

doj_23910

Abstract:

Lichen sclerosus (LS) is a mucocutaneous disease with uncommon oral involvement. The etiology is not yet well understood, but LS has been associated with autoimmune, genetic, and immunological factors. We report a 47-year-old man with LS that exhibited an asymptomatic white plaque with red patches on the maxillary alveolar mucosa extending to the labial mucosa. He had no other skin disease. Positive immunostaining for tenascin and scarcity of fibronectin suggested extracellular matrix reorganization. Elastin immunostaining indicated a reduction of elastic fibers. Immunoeexpression of collagen IV in blood vessels and its absence in the epithelial basement membrane, together with diffuse MMP-9 immunoeexpression, suggested altered proteolytic activity. Mast cell staining bordering areas of sclerosis indicated a possible role in the synthesis of collagen. IgG4 positivity in plasma cells suggested a role in the fibrogenesis. This is an unusual presentation



of oral LS and we discuss immunohistochemical findings regarding cellular and extracellular matrix components.

Copyright Information:



Copyright 2014 by the article author(s). This work is made available under the terms of the Creative Commons Attribution-NonCommercial-NoDerivs4.0 license, <http://creativecommons.org/licenses/by-nc-nd/4.0/>



eScholarship
University of California

eScholarship provides open access, scholarly publishing services to the University of California and delivers a dynamic research platform to scholars worldwide.

Case Report

Oral lichen sclerosus expressing extracellular matrix proteins and IgG4-positive plasma cells

Flávia Caló de Aquino Xavier PhD¹, Alísio Alves Prates DDS², Clarissa Araújo Gurgel PhD^{1,3}, Túlio Geraldo de Souza MD⁴, Rodrigo Guimarães Andrade MSc⁵, Eduardo Antônio Gonçalves Ramos PhD³, Luciana Maria Pedreira Ramalho PhD⁶, Jean Nunes dos Santos PhD¹

Dermatology Online Journal 20 (9): 4

¹Laboratory of Surgical Pathology, School of Dentistry, Federal University of Bahia, Brazil

²Private Dentist, Bom Jesus da Lapa, Bahia, Brazil

³Postgraduate Program in Human Pathology, Oswaldo Cruz Foundation, Salvador, Bahia, Brazil

⁴Department of Pathology, Aliança Hospital, Salvador, Bahia, Brazil

⁵Department of Pathology, Português Hospital, Salvador, Bahia, Brazil

⁶Department of Stomatology, School of Dentistry, Federal University of Bahia, Brazil

Correspondence:

Jean Nunes dos Santos
Laboratório de Patologia Cirúrgica - UFBA
Avenida Araújo Pinho, 62, Canela, Salvador, Bahia, Brazil, 40110-150
Phone: 55 71 3283 9019
Fax: 55 71 3283 8962

Abstract

Lichen sclerosus (LS) is a mucocutaneous disease with uncommon oral involvement. The etiology is not yet well understood, but LS has been associated with autoimmune, genetic, and immunological factors. We report a 47-year-old man with LS that exhibited an asymptomatic white plaque with red patches on the maxillary alveolar mucosa extending to the labial mucosa. He had no other skin disease. Positive immunostaining for tenascin and scarcity of fibronectin suggested extracellular matrix reorganization. Elastin immunostaining indicated a reduction of elastic fibers. Immunoexpression of collagen IV in blood vessels and its absence in the epithelial basement membrane, together with diffuse MMP-9 immunoexpression, suggested altered proteolytic activity. Mast cell staining bordering areas of sclerosis indicated a possible role in the synthesis of collagen. IgG4 positivity in plasma cells suggested a role in the fibrogenesis. This is an unusual presentation of oral LS and we discuss immunohistochemical findings regarding cellular and extracellular matrix components.

Keywords: lichen sclerosus et atrophicus; oral cavity; immunohistochemistry; metalloprotein; IgG4.

Introduction

Lichen sclerosus is a chronic inflammatory disease of unknown etiology, which affects the skin and mucous membranes. The disease is seen mainly in white postmenopausal women, involving some anogenital sites in 85-98% of cases and extragenital sites in only 15-20% [1,2]. Involvement of the oral mucosa in the absence of simultaneous genital or skin lesions is also uncommon [3,4]. Despite its idiopathic etiology, associations of LS with autoimmune and sex hormone disorders, genetic and immunological factors [5,6], and infection with possible role of *Borrelia burgdorferi* involvement have been proposed [7,8].

The involvement of extracellular matrix (ECM) components in LS has been investigated [9-12]. The hyaline zone seen in LS seems to be related to changes in collagen fiber alignment related to the interposition of glycoproteins [9,10,13,14], glycosaminoglycans, and proteoglycans [11,15]. Furthermore, the association of these alterations with mechanisms of

collagen fiber synthesis and degradation [16] and absence of the elastic fiber system [10] indicates the occurrence of changes in cell-cell and cell-ECM interactions and in the catabolism of ECM components in LS [12].

The head and neck has more commonly been affected by a fibroinflammatory condition named immunoglobulin G₄-related sclerosing disease that shows a male predominance [17]. It involves lymphoplasmacytic infiltrate, elevated serum IgG₄, and IgG₄-positive plasma cells and was first described in autoimmune pancreatitis [17,18]. Further, other morphological alterations also include obliterative vasculitis and storiform sclerosis [19].

This study reports a case of oral LS in which remodeling of ECM components and IgG₄-positive plasma cells were detected by immunohistochemistry. In addition, the clinical and histological features of the case were compared with cases reported in the literature.

Case synopsis

A 47-year-old man, a smoker and recovering alcoholic, was referred for analysis of an asymptomatic white spot that could not be scraped off. The patient reported no history of trauma. Clinically, the lesion appeared as a well-delimited white spot with red patches resembling telangiectasis and was located in the maxillary alveolar mucosa, extending to the labial frenum (Figure 1A).

The lesion was discovered accidentally and measured approximately 2 x 1.5 cm. Alveolar bone loss was detected radiographically (Figure 1B) and the patient had a recent history of tooth extraction in the region. He was in good health and did not use any medication. The clinical diagnosis was erythroleukoplakia. An incisional biopsy was obtained and microscopic analysis revealed a stratified parakeratinized squamous epithelium of variable thickness exhibiting hydropic degeneration of basal cells and cleft-like subepithelial spaces (Figure 2A). The connective tissue of the lamina propria was acellular and hypocellular and showed either areas of lymphedema (Figure 2A) or collagen homogenization (Figure 2B) that in areas displaced the band-like inflammation (Figure 2C). This inflammation consisted predominantly of lymphocytes although plasma cell plaques were also seen. Perivascular inflammation, obliterative vasculitis (Figure 2D), and basement membrane hyalinization (Figure 2E) were sometimes observed. On the basis of the clinical and histopathological features, the diagnosis of LS was established.

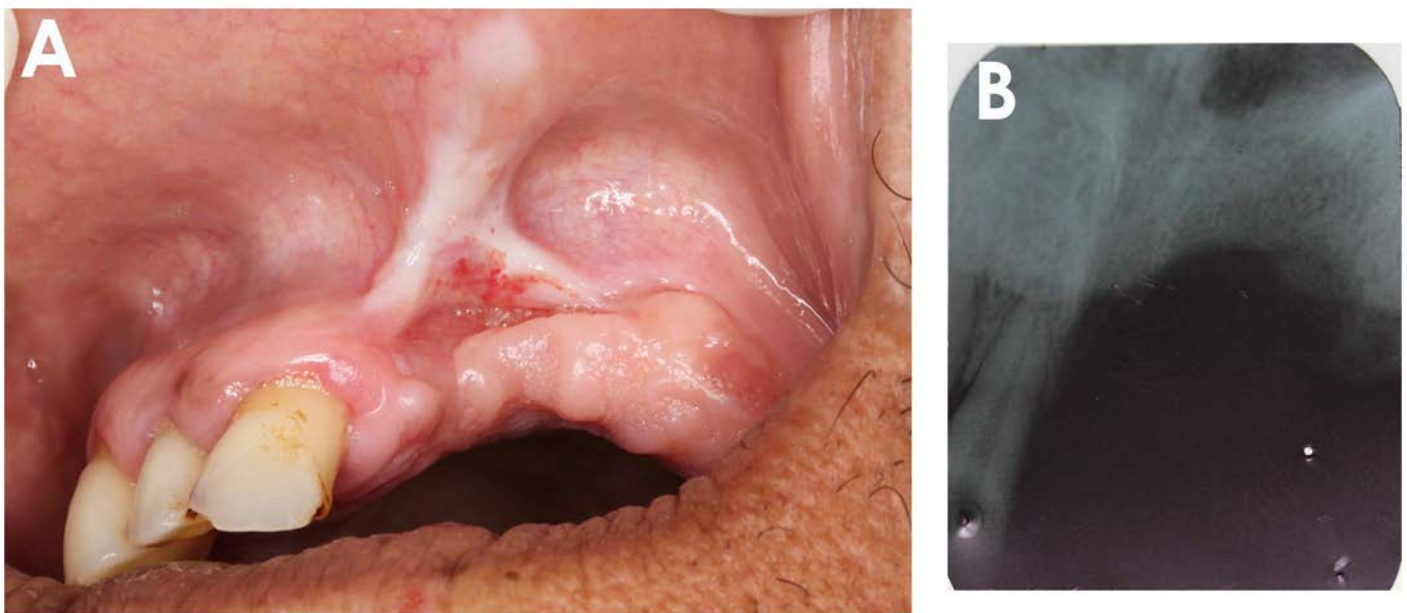

Figure 1. Oral LS characterized by a white patches and red spot resembling telangiectasis

Weigert orcein stain and immunohistochemistry by the immunoperoxidase method for the detection of tenascin, fibronectin, collagen IV, matrix metalloproteinase 9 (MMP-9), mast cells, CD68, CD3, CD45RO, IgG₄, p53 and Ki-67 were used to aid understanding of the disease. The results are summarized in Table 1.

Briefly, for immunohistochemistry, the fixed tissue was cut into 4 μ m sections and the specimens were mounted on silanized glass slides. After deparaffinization, the slides were transferred to 10 mmol/L sodium citrate buffer and heated for 20 min at 95°C for antigen retrieval. Next, the slides were washed in phosphate-buffered saline (PBS) and incubated for 30 min in peroxidase block to quench any endogenous peroxidase activity. After washing in PBS, the slides were incubated for 10 min in serum block and were then incubated with the prediluted primary antibody overnight in a moist chamber. Primary antibody specifications and reaction conditions are listed in Table 1. The slides were rinsed in PBS and incubated for 30 min with the biotinylated secondary antibody. After rinsing in PBS, the slides were incubated with the horseradish peroxidase-streptavidin

complex (DAKO Corporation, Carpinteria, CA, USA) for 30 min. Finally, the reaction was developed with 3,3-diaminobenzidine (DAKO Corporation, Carpinteria, CA, USA) as chromogen and the sections were washed in distilled water and counterstained with hematoxylin.

Histochemical and immunohistochemical analysis revealed an altered distribution of ECM components (Table 2). These changes included a consistent decrease of elastic fibers in areas of sclerosis (Figure 2F), indicating the loss of elastic fibers, and an occasional increase adjacent to the epithelium and site of inflammation. The increased immunostaining for tenascin in the lamina propria, particularly in the area of sclerosis (Figure 3A), corroborates the reorganization of ECM in this lesion. In addition, fibronectin immunoexpression was decreased particularly in lymphedema areas, with the observation of a small increase of fibronectin in the intermediate and deep layers of the lamina propria, corresponding to the band of inflammatory cells (Figure 3B), as well as in focal areas of the lamina propria. Immunostaining for collagen IV was commonly seen in blood vessels, but was not detected in the cleft-like spaces of the epithelial basement membrane. MMP-9 was expressed in epithelial cells, fibroblasts, inflammatory cells, ECM adjacent to the epithelium, and in its deeper region (Figure 3C).

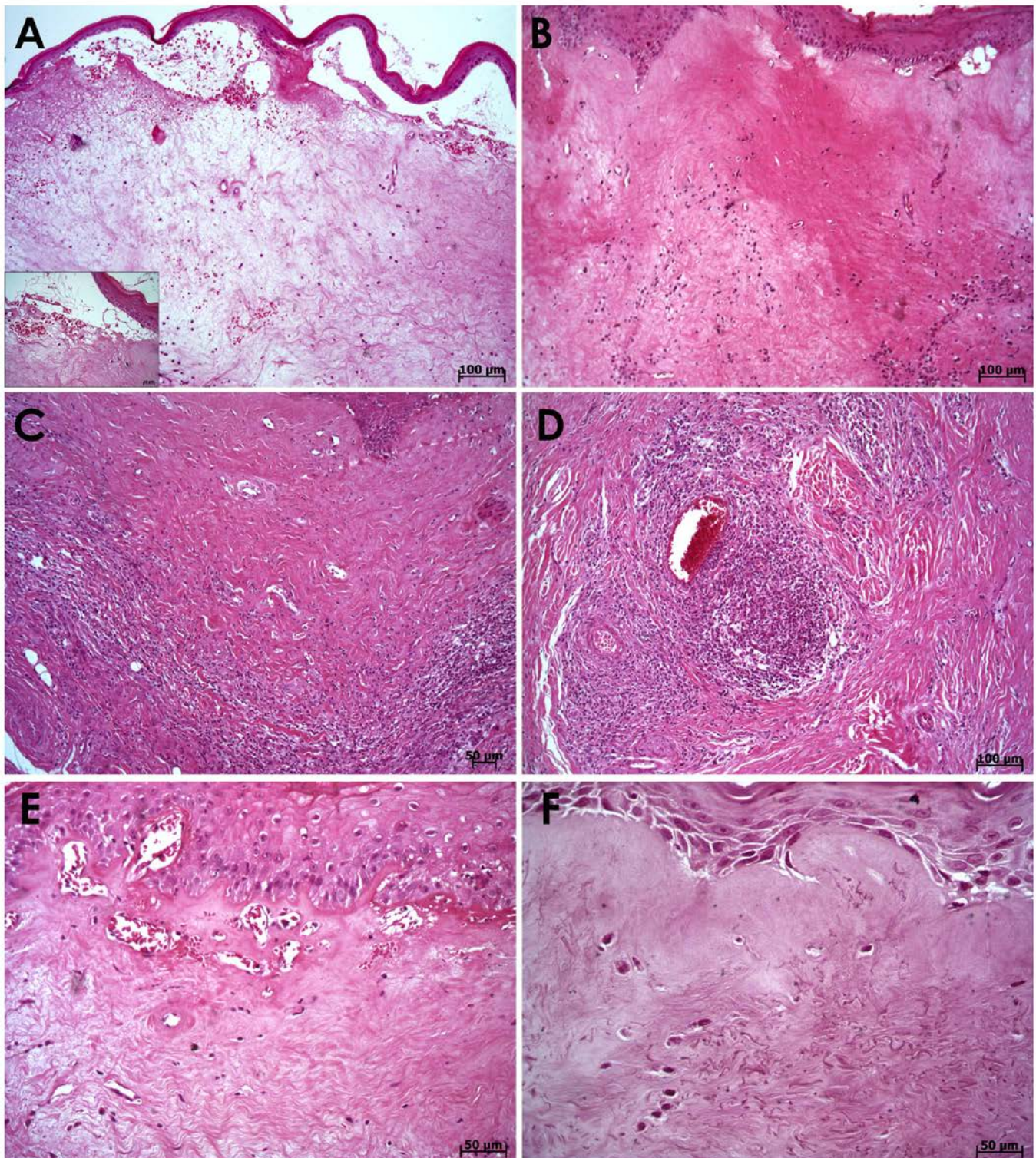

Figure 2. (A) Oral mucosa covered by atrophic epithelium exhibits cleft-like spaces and marked lymphedema in the superficial and deep lamina proprias. (B) Lamina propria shows areas with marked collagen homogenization and other hypocellularity. (C) Deep lamina propria shows collagen displacing the band-like inflammatory infiltrate. (D) Obliterative vasculitis is exhibited. (E) The epithelium displays thick and hyaline basal membrane and collagen homogenization. (F) Marked reduction of elastic fibers is shown in areas of sclerosis.

Intense and diffuse mast cell immunostaining was observed (Figure 3D). Mast cells were irregularly dispersed in the lamina propria, bordering the area of sclerosis. Scarce immunoexpression of CD68 was randomly seen in the mucosa. Focal immunoexpression of CD3 and intense and diffuse immunoexpression of CD45RO were detected in the inflammatory infiltrate. In contrast, positive IgG4 immunostaining was observed in plasma cells and lymphocytes, mainly in areas of vasculitis and, less frequently, in areas of sclerosis (Figure 3E). A low Ki-67 labeling index (Figure 3F) and weak expression of p53 in basal and parabasal cells were also observed in the present case.

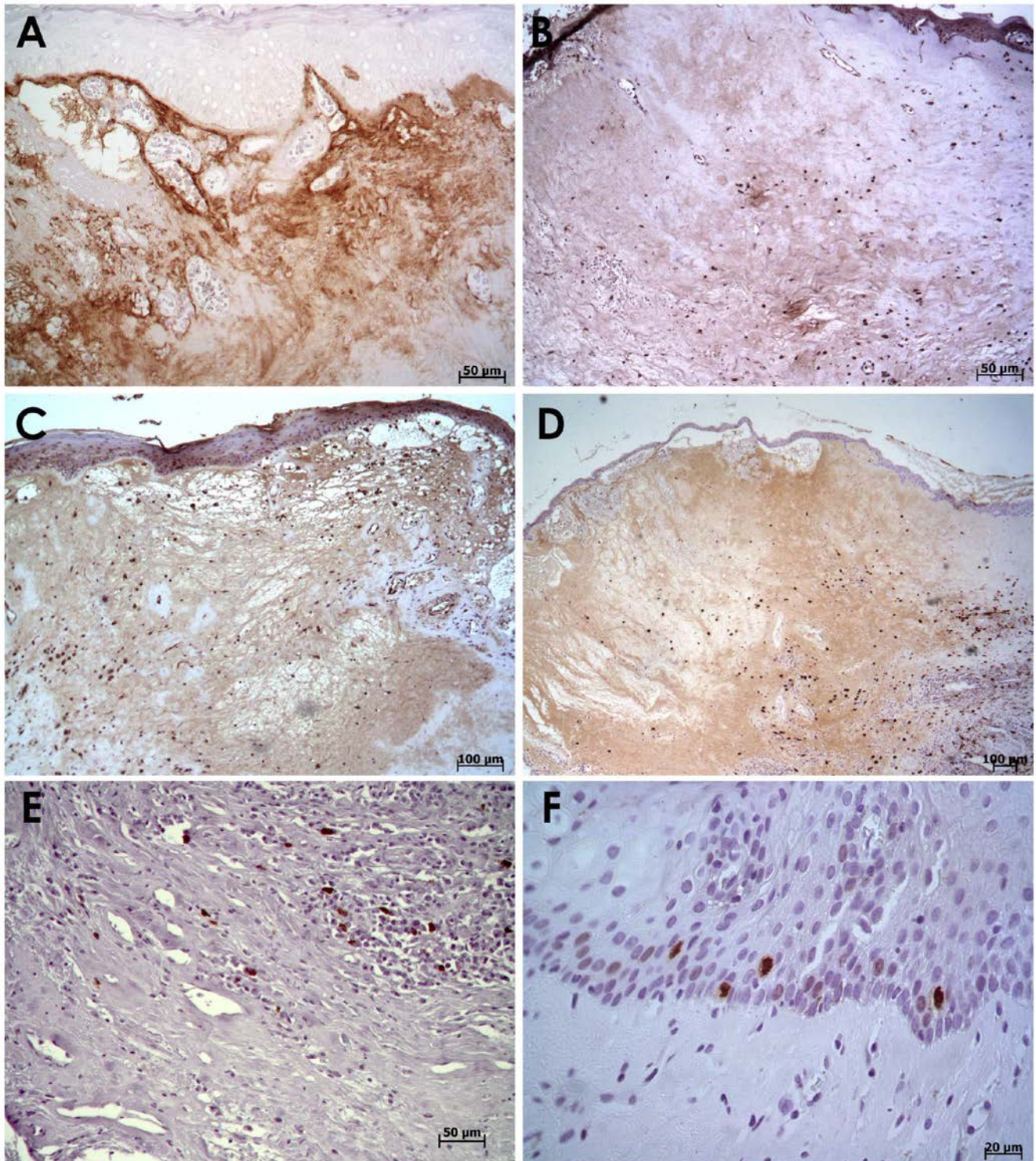

Figure 3. (A) Strong immunostaining of tenascin is shown throughout lamina propria. Note thickness of basement membrane highlighted by the tenascin. (B) Weak immunostaining is present especially in lymphedema areas. (C) Epithelial and stromal cells and collagen fibers weakly immunostained for MMP-9. (D) Diffuse population of mast cells throughout lamina propria (E) Plasma cells and lymphocytes immunostained for IgG4. (F) Rare epithelial cells immunopositive for Ki-67

The oral lesion was excised surgically. After one year of follow-up, the patient remains asymptomatic, without functional or cosmetic concerns, and did not develop any new oral lesions. The patient was also referred to a dermatologist for detailed investigation of skin lesions and did not show any skin or anogenital lesions.

Discussion

Oral LS is uncommon and, to the best of our knowledge, nearly 87 cases have been reported in the international literature (PubMed 1957-2014). In addition to the present case, the oral mucosa, with extension to the labial mucosa, was a common oral site [20-22], as well as the vermilion of the lip [22, 23]. Oral LS can also affect the palate [21], gingiva [8,22], and tongue [22,23,25]. It may frequently occur in the absence of skin or genital lesions [22, 25-28]. The present case was an almost 50-year-old man who presented with a white and telangiectatic lesion without any skin or genital lesions. Other clinical features including white flat spots or plaques of variable size have been also reported [1,21,23].

Clinically, the differential diagnosis of oral LS includes lichen planus, leukoplakia, oral submucosal fibrosis, chronic hyperplastic candidiasis, and other white flat mucosal lesions [20]. However, the present case fulfills the morphological criteria of LS reported in previous studies [4,21,22]. The lesion consisted of predominantly reduced squamous epithelium exhibiting hydropic degeneration of basal cells and detachment of the epithelial-connective tissue interface, accompanied by a homogenous acellular zone, underlying chronic inflammation, and areas of lymphedema. Other findings included edema and hyalinization, which are expected to occur after the edematous phase in LS [1,29,30]. We also found vasculitis, which has not yet been noticed by others [4,19,31].

This study showed that tenascin and fibronectin played a significant role in the present case as their expression was altered. This finding is in accordance with those found by Farrel et al [10] in vulvar LS. These authors detected increased immunoexpression of tenascin in the upper dermis corresponding to the area of sclerosis and relatively low expression in the band-like inflammatory infiltrate. Reduced expression of fibronectin was noted in the upper dermis and a slight increase in the intermediate and deep layers of the dermis corresponding to the inflammation area [10]. In the present case, elastic fibers were scarce in the lamina propria, in agreement with previous reports on oral LS [22].

The present results also revealed a significant increase in the immunoexpression of MMP-9, with the observation of a larger number of positive cells in the lamina propria adjacent to the epithelium, suggesting the participation of proteases in the pathogenic process. It is known that most of the proteolytic activity of tumor cells is derived from the adjacent stroma and from immune system cells, as demonstrated for vulvar carcinoma, vulvar intraepithelial neoplasia, and LS [32]. Oliveira et al [12] also observed a larger number of keratinocytes and inflammatory and stromal cells immunopositive for MMP-2, MMP-9, TIMP-1, and TIMP-2 in LS samples when compared to normal skin samples. These authors highlighted that molecular factors involved in the degradation of ECM in LS, such as the expression and secretion of MMPs and their tissue inhibitors, are hallmarks in the progression of this intriguing disease of unknown etiology.

Mast cells trigger the early events of neoplastic progression by the activation of fibroblasts or by ECM remodeling and activation of angiogenesis [33,34]. The intense mast cell immunostaining observed in the present case agrees with these functions, particularly ECM remodeling, suggesting a crucial role of these cells in the synthesis of homogeneous collagen found in this disease. In addition, mast cell degranulation may stimulate cell proliferation, a fact suggesting tryptase-induced proliferation. However, MIB-1+ keratinocytes have also been detected in the absence of mast cells, a finding indicating that the intraepithelial localization of mast cells is not a prerequisite for the proliferation of keratinocytes [35]. A previous study demonstrated a role of these cells in antigen presentation [36].

IgG4-positive plasma cells and lymphocytes were also detected in the present case, particularly in areas of vasculitis and, less frequently, in areas of sclerosis and collagen homogenization. The same changes are observed in IgG4-related sclerosing disease [37]. It is postulated that the infiltrate of IgG4-positive plasma cells coexists with fibrosis. Although this is not well established [38], one may speculate that IgG4-positive cells play a role in fibrogenesis and tissue remodeling in oral LS [38,39]. Further studies including larger series are needed to confirm this hypothesis.

Markers of cell proliferation, such as Ki-67 and tumor suppressor proteins (e.g., p53), are significantly overexpressed in genital LS. Extragenital LS differs significantly from genital LS in terms of cell cycle regulation and proliferation rates. Although cases of malignant transformation of LS, particularly genital LS, have been reported [40], the low Ki-67 labeling index and weak expression of p53 in basal and parabasal cells observed in the present case do not support this hypothesis, in agreement with previous findings [41].

Treatment of oral LS is generally may not be necessary because the disease is usually asymptomatic. However, some patients feel a slight discomfort and pain which can be explained by sclerosis of the lesion [3,24,28]. So far, no effective curative therapies are available for oral LS. Topical application or intralesional injection of corticosteroids has been used successfully in some cases of oral LS [24,29]. The present patient was submitted to surgical excision of the lesion, which was successful after one year of follow-up. Schulten et al [28] also adopted this approach and obtained success after 7.5 years of follow-up.

Finally, this study reported a case of oral LS presenting as a single manifestation of the disease showing that cellular and matrix extracellular components such as mast cells, fibronectin, and tenascin participate on the tissue remodeling of this lesion. However, other studies highlighting the relationship between these components and IgG4 are encouraged. Furthermore, our findings do not support the hypothesis of malignant alteration of oral LS.

Table 1. Primary antibodies (source and clone specification), dilution, antigen retrieval and brand used in immunohistochemistry.

Antibody	Clone	Dilution	Antigen Retrieval	Brand
CD3	F7.2.38	1:50	Citrate buffer pH 6.0	DAKO
CD45RO	UCHL 1	1:50	Citrate buffer pH 6.0	DAKO
CD68	PG-M1	1:100	Citrate buffer pH 6.0	DAKO
Collagen IV	CIV 22	1:50	Citrate buffer pH 6.0	DAKO
Elastin	BA-4	1:100	Trypsin 1%	NovoCastra
Fibronectin	FBN11	1:50	Trypsin 1%	DBS
IgG4	MRQ-44	1:200	Citrate buffer pH 6.0	Monosan
Ki-67	MIB-1	1:100	Citrate buffer pH 6.0	Dako
Mast Cell	AA1	1:50	Trypsin 1%	Dako
MMP-9	Poli	1:50	No recovery	DBS
p53	318-6-11	1:50	Citrate buffer pH 6.0	Dako
Tenascin C	49	1:100	Citrate buffer pH 6.0	Leica

Table 2. Immunostaining profile of the present case of oral lichen sclerosis

Antibody	Epithelium	Upper lamina propria/ area of sclerosis	Intermediate lamina propria/ inflammatory infiltrate	Deep lamina propria	Cell type and/or structure involved
Elastin	-	-	+a	-	ECM and blood vessels
Tenascin	-	+++b	++b	-	ECM, epithelial basement membrane and blood vessels
Fibronectin	-	+b	++b	-	ECM, lymphocytes and plasma cells/vasculitis
Collagen IV	-	-	-	-	Blood vessels
MMP-9	+b	+b	++b	++b	ECM, fibroblasts, lymphocytes and plasma cells/vasculitis
Mast cell	-	+b	+++b	++b	
CD68	-	+a	+a	+a	
IgG4	-	-	+a	-	Lymphocytes and plasma cells/vasculitis
Ki-67	+a	-	-	-	Basal and suprabasal cells
p53	+a	-	-	-	Basal and suprabasal cells

-, no staining; +, weak staining; ++, moderate staining; +++, strong staining; ^afocal; ^bdiffuse. ECM: extracellular matrix.

References

- Meffert JJ, Davis BM, Grimwood RE. Lichen sclerosis. J Am Acad Dermatol. 1995 Mar;32(3):393-416; quiz 417-8. [PMID: 7868709]
- Powell JJ, Wojnarowska F. Lichen sclerosis. Lancet. 1999 May 22;353(9166):1777-83. [PMID: 10348006]
- Buajeeb W, Kraivaphan P, Punyasingh J, Laohapand P. Oral lichen sclerosis et atrophicus. Oral Surg Oral Med Oral Pathol Oral Radiol Endod. 1999 Dec;88(6):702-6. [PMID: 10625853]
- Sherlin HJ, Ramalingam K, Natesan A, Ramani P, Premkumar P, Thiruvenkadam C. Lichen sclerosis of the oral cavity. Case report and review of literature. J Dermatol Case Rep. 2010 Dec 19;4(3):38-43. [PMID: 21886748]
- Scurry J, Beshay V, Cohen C, Allen D. Ki67 expression in lichen sclerosis of vulva in patients with and without associated squamous cell carcinoma. Histopathology. 1998 May;32(5):399-404. [PMID: 9639113]
- Smith YR, Haefner HK. Vulvar lichen sclerosis : pathophysiology and treatment. Am J Clin Dermatol. 2004;5(2):105-25. [PMID: 15109275]
- Fistarol SK, Itin PH. Diagnosis and treatment of lichen sclerosis: an update. Am J Clin Dermatol. 2013 Feb;14(1):27-47. [PMID: 23329078]
- George AA, Hixson CD, Peckham SJ, Tyler D, Zelger B. A case of oral lichen sclerosis with gingival involvement and Borrelia identification. Histopathology. 2014 Jul;65(1):146-8. [PMID: 24387701]
- Soini Y, Pöllänen R, Autio-Harmainen H, Lehto VP. Tenascin expression in lichen sclerosis. Int J Gynecological Pathol. 1997 Oct;16(4):313-8. [PMID: 9421069]

10. Farrell a M, Dean D, Charnock FM, Wojnarowska F. Alterations in distribution of tenascin, fibronectin and fibrinogen in vulval lichen sclerosus. *Dermatology*. 2000;201(3):223-9. [PMID: 11096193]
11. Corrêa AC, Azevedo L, Almeida G, Do Val I, Cuzzi T, Takiya CM. Decorin and chondroitin sulfate distribution in vulvar lichen sclerosus: correlation with distinct histopathologic stages. *J Reprod Med*. 2007 Jan;52(1):38-42. [PMID: 17286067]
12. De Oliveira G a P, De Almeida MP, Soares F a, De Almeida Filho GL, Takiya C, Otazu IB, Nasciutti LE. Metalloproteinases 2 and 9 and their tissue inhibitors 1 and 2 are increased in vulvar lichen sclerosus. *Eur J Obstet Gynecol Reprod Biol*. 2012 Mar;161(1):96-101. [PMID: 22200256]
13. Peyrol S, Takiya C, Cordier JF, Grimaud JA. Organization of the connective matrix of the sarcoid granuloma. Evolution and cell-matrix interactions. *Ann N Y Acad Sci*. 1986;465:268-85. [PMID: 3460382]
14. Gamble CN. The pathogenesis of hyaline arteriolosclerosis. *Am J Pathol*. 1986 Mar;122(3):410-20. [PMID: 2420184]
15. Kuroda K, Fujimoto N, Tajima S. Abnormal accumulation of inter-alpha-trypsin inhibitor and hyaluronic acid in lichen sclerosus. *J Cutan Pathol*. 2005 Feb;32(2):137-40. [PMID: 15606672]
16. Hewitt J. Histologic criteria for lichen sclerosus of the vulva. *Journal Reprod Med*. 1986 Sep;31(9):781-7. [PMID: 2430102]
17. Bhatti RM, Stelow EB. IgG4-related disease of the head and neck. *Adv Anat Pathol*. 2013 Jan;20(1):10-6. [PMID: 23232567]
18. Umehara H1, Okazaki K, Masaki Y, Kawano M, Yamamoto M, Saeki T, Matsui S, Sumida T, Mimori T, Tanaka Y, Tsubota K, Yoshino T, Kawa S, Suzuki R, Takegami T, Tomosugi N, Kurose N, Ishigaki Y, Azumi A, Kojima M, Nakamura S, Inoue D; Research Program for Intractable Disease by Ministry of Health, Labor and Welfare (MHLW) Japan G4 team. A novel clinical entity, IgG4-related disease (IgG4RD): general concept and details. *Mod Rheumatol*. 2012 Feb;22(1):1-14. [PMID: 21881964]
19. Cesinaro AM, Lonardi S, Facchetti F. Granuloma faciale: a cutaneous lesion sharing features with IgG4-associated sclerosing diseases. *Am J Surg Pathol*. 2013 Jan;37(1):66-73. [PMID: 23211291]
20. Kim CY, Kim JG, Oh CW. Treatment of oral lichen sclerosus with 1% pimecrolimus cream. *Ann of Dermatol*. 2010 Aug;22(3):326-9. [PMID: 20711272]
21. De Araújo VC, Orsini SC, Marcucci G, De Araújo NS. Lichen sclerosus et atrophicus. *Oral Surg Oral Med Oral Pathol*. 1985 Dec;60(6):655-7. [PMID: 3865138]
22. Azevedo RS, Romañach MJ, de Almeida OP, Mosqueda-Taylor A, Vega-Memije ME, Carlos-Bregni R, Contreras-Vidaurre E, López-Jornet P, Saura-Inglés A, Jorge J.. Lichen sclerosus of the oral mucosa: clinicopathological features of six cases. *Int J Oral and Maxillofac Surg*. 2009 Aug;38(8):855-60. [PMID: 19395238]
23. Attili VR, Attili SK. Lichen sclerosus of lips: a clinical and histopathologic study of 27 cases. *Int J Dermatol*. 2010 May;49(5):520-5. [PMID: 20534086]
24. Siar CH, Ng KH. Oral lichen sclerosus et atrophicus: (report of a case). *J Oral Med*. 1985 Jul-Sep;40(3):148-50. [PMID: 3861817]
25. Chaudhry SI, Morgan PR, Neill SM. An unusual tongue. *Clin Exp Dermatol*. 2006 Nov;31(6):831-2. [PMID: 17040274]
26. Liu Y, Hua H, Gao Y. Oral lichen sclerosus et atrophicus - literature review and two clinical cases. *Chin J Dent Res*. 2013;16(2):157-60. [PMID: 24436952]
27. Macleod RI, Soames J V. Lichen sclerosus et atrophicus of the oral mucosa. *British J Oral Maxillofac Surg*. 1991 Feb;29(1):64-5. [PMID: 2004082]
28. Schulten EA, Starink TM, Van der Waal I. Lichen sclerosus et atrophicus involving the oral mucosa: report of two cases. *J Oral Pathol Med*. 1993 Sep;22(8):374-7. [PMID: 8283403]
29. Van der Avoort I a M, Van der Laak J a WM, Otte-Höller I, Van de Nieuwenhof HP, Massuger LF, de Hullu JA, van Kempen LC. The prognostic value of blood and lymph vessel parameters in lichen sclerosus for vulvar squamous cell carcinoma development: an immunohistochemical and electron microscopy study. *Am Obstet Gynecol*. 2010 Aug;203(2):167.e1-8. [PMID: 20417485]
30. Mihara Y, Mihara M, Hagari Y, Shimao S. Lichen sclerosus et atrophicus. A histological, immunohistochemical and electron microscopic study. *Arch Dermatologic Res*. 1994;286(8):434-42. [PMID: 7864656]
31. Apalla Z, Lallas A. Photoletter to the editor Dermoscopy of atypical lichen sclerosus involving the tongue *J Dermatol Case Rep*. 2012 Jun 30;6(2):57-8. [PMID: 22826722]
32. Regauer S, Liegl B, Reich O, Beham-Schmid C. Vasculitis in lichen sclerosus: an under recognized feature? *Histopathol*. 2004 Sep;45(3):237-44. [PMID: 15330801]
33. Balkwill F, Charles KA, Mantovani A. Smoldering and polarized inflammation in the initiation and promotion of malignant disease. *Cancer cell*. 2005 Mar;7(3):211-7. [PMID: 15766659]
34. Coussens LM, Raymond WW, Bergers G, Laig-Webster M, Behrendtsen O, Werb Z, Caughey GH, Hanahan D. Inflammatory mast cells up-regulate angiogenesis during squamous epithelial carcinogenesis. *Genes Dev*. 1999 Jun 1;13(11):1382-97. [PMID: 10364156]
35. Van de Nieuwenhof HP, Hebeda KM, Bulten J, Otte-Holler I, Massuger LF, de Hulle JA, van Kempen LC. Specific intraepithelial localization of mast cells in differentiated vulvar intraepithelial neoplasia and its possible contribution to vulvar squamous cell carcinoma development. *Histopathology*. 2010 Sep;57(3):351-62. [PMID: 20727018]
36. De Assis Caldas Pereira F, Gurgel CAS, Ramos EA, Vidal MT, Pinheiro AL, Jurisic V, Sales CB, Cury PR, dos Santos JN. Distribution of mast cells in benign odontogenic tumors. *Tumour Biol*. 2012 Apr;33(2):455-61. [PMID: 22125027]
37. Kamisawa T, Okamoto A. IgG4-related sclerosing disease. *World J* 2008 Jul 7;14(25):3948-55. [PMID: 18609677]
38. Cesinaro AM, Lonardi S, Facchetti F. Granuloma faciale: a cutaneous lesion sharing features with IgG4-associated sclerosing diseases. *American J Surg Pathol*. 2013 Jan;37(1):66-73. [PMID: 23211291]

39. Tian W, Yakirevich E, Matoso A, Gnepp DR. IgG4(+) plasma cells in sclerosing variant of mucoepidermoid carcinoma. *American J Surg Pathol*. 2012 Jul;36(7):973-9. [PMID: 22743285]
40. Rolfe KJ, Crow JC, Reid WMN, Benjamin E, MacLean a B, Perrett CW. The effect of topical corticosteroids on Ki67 and p53 expression in vulval lichen sclerosus. *British J of Dermatol*. 2002 Sep;147(3):503-8. [PMID: 12207591]
41. Gambichler T, Kammann S, Tigges C, Kobus S, Skrygan M, Meier JJ et al. Cell cycle regulation and proliferation in lichen sclerosus. *Regul Pept*. 2011 Apr 11;167(2-3):209-14. [PMID: 21329728]